

AYURLINE

International Journal of Research in Indian Medicine

Role of Ayurvedic parasurgical procedures in the successful acceptance of graft in non-healing venous ulcer- A Case Study.

Samiksha Madhukar Bhuran^{*1}, Ashok Pawar²

1. PG Scholar.

 Associate Professor Shalyatantra Dept, M. E. S. Ayurved Mahavidyalaya, Ghanekhunt, Maharashtra.

*Corresponding Author: email id- drsamikshasurgery66@gmail.com

ABSTRACT-

Venous ulcer is one of the common and difficult to treat cases as it has a high recurrence rate and non-healing nature, failure of graft acceptance, and many

aggravating factors. Treatment is mostly surgical and not affordable to everyone. Many theories were proposed to find the exact cause of the condition and yet it is uncertain. Avurvedic protocol based helps in treating such treatments conditions thereby improving the agni, bala, satva of such patients along with successful healing. As the treatment is time taking and the patient already has an idea about it, stepwise treatment plays a major role and hence it is a topic were observational studies are required. This paper highlights the role of Ayurvedic protocol in a complicated case with previous surgical histories, failure, and co morbid where amputation and failure of graft was already suggested to the patient previously.

KEYWORDS-

venous ulcer, leech therapy, *vranadhoopana*, non-healing ulcer, siragata dushta vrana.

INTRODUCTION-

Treating varicose ulcer without recurrence has got very less success rate and many patients seeking treatment are seen with history of relapse and nonhealing wound. Some commenter's consider it under siragata dushta vrana .The overall incident rate in male is 0.76% and1.42% in the female population¹.At present, ambulatory venous hypertension is the only accepted cause of ulceration. It is important to try and define the exact mechanism of ulcer development. The venous hypertension may be the result of primary valve incompetence of the saphenous veins, incompetence of the perforating veins or incompetence or obstruction of the deep veins².Venous disease is responsible for between 60% and 70% of all ulcers in the lower leg³. Successful treatment is most frequently that of non-operative measures to improve venous return. this has restored healthy When granulation tissue to the base of a large ulcer but re-epithelialization from the edges is slow, a split skin graft can speed the final healing⁴. In sushrut samhita, 60upakramas their individual and significance is mentioned⁵. On the other hand, basic seven pillars of wound management called as "saptopakrama" are also stated⁸. Carak samhita which contains mainly the internal medicine, have also described 36 upakramas⁹. Proper bandaging techniques depending of type of wounds is also referred from *"Agropaharaniya adhyaya"* ⁶. Leech therapy is effectivebuerger's disease and also in other peripheral vascular diseases⁷. Leech therapy is mainly indicated in pitta dosha predominance disorders¹⁰. raktaj All and these references together have contributed in this case.

CASE REPORT-

57 year old male patient was admitted on 23/12/2020 with progressing gross ulcer over Right lower limb since 9 years, and history of fever, swelling and foul smelling discharge.

P/S/H-

- 1) D2- D3 Decompression (Koch's spine) 22/11/2008.
- 2) Right leg varicose vein stripping and ligation- 06/01/2017.

P/M/H- No history of diabetes or hypertension.

- Gross varicose ulcer above right ankle.
- Irregular margins, sloping edges.
- *Necrosed* tissue near calf with history of maggots.
- Foul smelling wound with peripheral blackish discoloration.
- Dorsalis pedis+.

The following Ayurvedic protocol was followed:

- 1. *Vranakarma* was done on daily basis in which necrosed tissue and slough was dissected.
- 2. Vranashodhana taila was used in the dressing.
- Vranadhoopana was done with coarse powders of:Shunthi (zingiber officinale), Raal (canarium strictum), Agaru (Aquilaria agallocha), Vacha (Acorus Calamus).

4. Jalaukavacharana was done after researchevery 3-4 days and it significantly reduced peripheral oedema with

- discoloration.5. Jatyadi taila was added for dressing later.
- 6. After achieving healthy granulation, split thickness skin grafting was done under spinal anaesthesia.
- 7. Post-operative vranakarma was done with NS, betadine, jatyadi taila and vranashodhan taila in between.
- 8. Orally, Triphala guggul, chandraprabha vati, gandhak rasayana, varunadi kashayam were given. Antibiotics were given as and when required.

L/E-

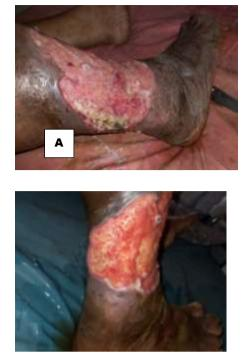

Fig. A: On day 1, when the patient was attented in the opd;

Fig. B: Reduced slough after 4 days (vranashodhana taila used for dressing)

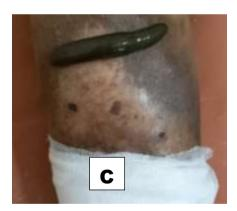

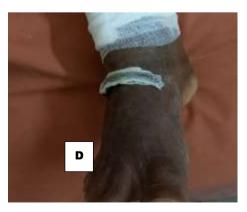

Fig. C: leech therapy along with significant reduction of black discoloration seen around previous leech application spots.

Fig. D: significant decrease in edema over foot due to leech therapy.

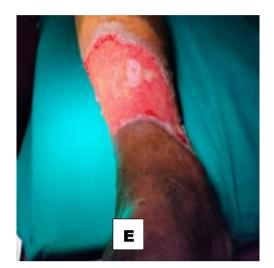

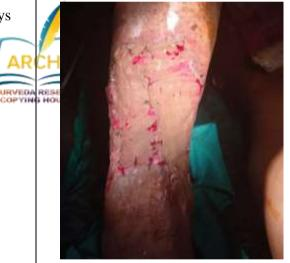

Fig. E: pre-op wound with healthy granulation, reduced edema & discoloration.

Fig. F: Intra operative status of spilt thickness skin grafting.

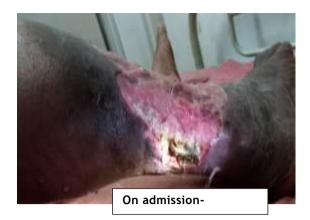

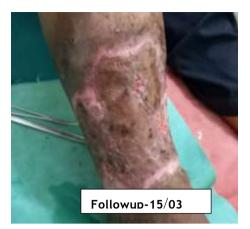

OSERVATIONS-

Lakshanas	On admission 23/12/20	During vranakarma 26 /12 /20	After vranadhupana 30 /12 /20	After2settingsofleech therapy	POD 20 15/03/21
Pain	+++	+++	++	+	-
Discharge	++++	+++	+	-	-
Foul smell	+++	++	-	-	-
Edema	+++	+++	+	-	-
Black	+++	+++	H	+	+
discoloration			<u> </u>		

DISCUSSION-



- Raktamokshana which has played a major role is nothing but type of 'Apatarpana' which is one of the major upakramas; hence classical references helped in the case.
- 2. Vranadhupana which means fumigation using dravyas like ghee, vacha, raal etc as described in texts are responsible for reducing secretions and pain (as dhoopan is mainly indicated in vataj, tivra shoolayukta, sravi vrana).
- 3. Vranakarma which included lekhana which facilitated granulation formation as superficial adherent slough was removed. Shodhana taila and jatyadi taila dressings made the wound suitable for grafting.

Diet plays a major role and specifically in a vranita. Yava godhuma, jeerna shali, saktu, mudga, dadim, patola, karavellaka etc when included in the diet facilitates speedy recovery.

CONCLUSION-

A complicated case where graft failure and amputatuion was adviced to the patientand hence it took 9 yrs for the patient to take decision of surgery even if there was a history of failure of previous striping and ligation surgery. Ayurvedic parasurgical procedures like vranadhoopana, jalaukavacharana, vrankarma and internal Ayurvedic medicions played a major role in treating the case. Also, wound is always a major concern, but peripheral edema, blackish

discoloration, foul smell and dicharge significantly reduces and good outcome can be achieved with leech therapy and vranadhupana. When the wound heals completely, sahachara taila dharasweda can be administered which helps in blood circulation and sthanik vata-pitta shaman thereby contributing in the prevention of recurrence.

REFERENCES-

- Margolis DJ, Bilker W, Santanna J, Baumgarten M. Venous leg ulcer: incidence and prevalence in the elderly. J Am Acad Dermatol. 2002 Mar;46(3):381-38
- Burnand K , venous Disorders; Williams N S; Christopher JK; Bailey and love's short practice of surgery; 25th; London; HodderArnold; 2008; p.934.
- Burnand K , venous Disorders; Williams N S; Christopher JK; Bailey and love's short practice of surgery; venous 25th; London; HodderArnold; 2008; p.933.
- W Stuart; operative management of vascular disease, M Farquharson, B Moran; Farquharson's textbook of operative general surgery; 9th; Great britan; Hodder Ernold; 2005; p.123.

- Acharya priyavat sharma; Dr. Anantaram sharma; Sushrut Samhita part- 2 ; Chaukhamba surabharti prakashan, Varanasi; Chikitsasthan; 2015; chapter 1,shlok number 137,138; p.173.
- Acharya priyavat sharma,Dr. Anantaram sharma, Sushrut samhita; part- 1 ;chaukhamba surabharti prakashan, Varanasi; sutrasthan, 2015; chapter 18, shlok number:18; p. 154.
- Kumar Mahesh. Role of Ayurvedic medicines and leech therapy in the management of burger's disease- A case report. J of Ayurveda and HolMed (JAHM).2014; 2(8):27.
- 8. Acharya priyavat sharma, Dr. Anantaram sharma; Sushrut samhita part- 1; chaukhambasurabharti prakashan, Varanasi; 2015; sutrasthan; chapter 17; shlok number-18; p. 150.
- Acharya priyavat sharma, vijay
 Shankar kale; carak samhita; chaukhamba Sanskrit sansthan; delhi; 2016; 20, 39 -43.
- 10. SrikanthaMurthyKR.AshtangaHrudaya,Sutrasthana.1sted.Varanasi,India:KrishnadasAcademy;1991:26/49.

Conflict of Interest:	DOI	Source of funding:
Non	https://doi.org/10.52482/ayurline.v5i03.544	Nil

Cite this article:

Role of Ayurvedic parasurgical procedures in the successful acceptance of graft in non-healing venous ulcer- A Case Study. Samiksha Madhukar Bhuran, Ashok Pawar

Ayurline: International Journal of Research In Indian Medicine 2021; 5(3):01-05